

체외수정 기술 후 발생한 자궁벽내 임신 1예

성균관대학교 의과대학 삼성제일병원 산부인과¹, 서울여성병원 산부인과²

1 . 1 . 1 . 1 . 2 . 2 . 1

Intramural Pregnancy after in vitro Fertilization and Embryo Transfer

Sun Hwa Cha¹, Chong Taik Park¹, Hae Suk Kim¹, Hyun Jung Song¹,
Eun Hee Kang², Hyun Jin Song², Inn Soo Kang¹

¹Department of Obstetrics and Gynecology, Samsung Cheil Hospital and Women's Healthcare Center, Sungkyunkwan University School of Medicine, Seoul, Korea,

²Department of Obstetrics and Gynecology, Seoul Women's Hospital, Incheon, Korea

Intramural pregnancy is an unusual ectopic gestation located within the uterine wall, completely surrounded by myometrium and separate from the uterine cavity, fallopian tube, or round ligament. It is known to be difficult to diagnose, and associated with a high rate of uterine rupture. We report a case of intramural pregnancy in which early diagnosis was made and successful treatment was done by dilatation and curettage. Diagnostic laparoscopy confirmed the absence of uterine rupture during the procedure. Therefore, conservation of fertility can be possible with early diagnosis of intramural pregnancy. To our knowledge, this is the first case report of intramural pregnancy following IVF-ET in Korea.

Key Words: Intramural pregnancy, IVF-ET, Conservative treatment

8-13

2.2~5.8%

1

1

2,3

2-6

: O , 31

: 0-0-0-0

: 13 ,

28~

, 7 30

2004 6 28

가

가 :
 : 3 6 2004
 7
 4
 Cook catheter 5
 tenaculum
 14
 21 , 24 β-hCG 148,
 7,215, 27,347 mIU/ml 가
 3
 24
 가
 : 130/80
 mmHg, 88 /min, 20 /min, 36.8

가
 : (23)
 β-hCG 43,100 mIU/ml
 12.9 g/dL, 38.9%, 247,000/mm³,
 7,190/ mm³
 16×13 mm
 2 mm
 29
 가 hypere-
 choic
 7 mm
 (Figure 1).



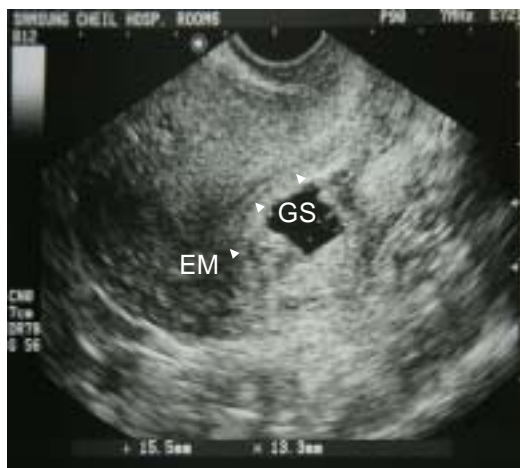

Figure 1. Transvaginal sonographic finding. A midline longitudinal scan demonstrates the gestational sac (GS) with yolk sac separated from the empty endometrial cavity (EM). Arrow heads show endometrial lining.



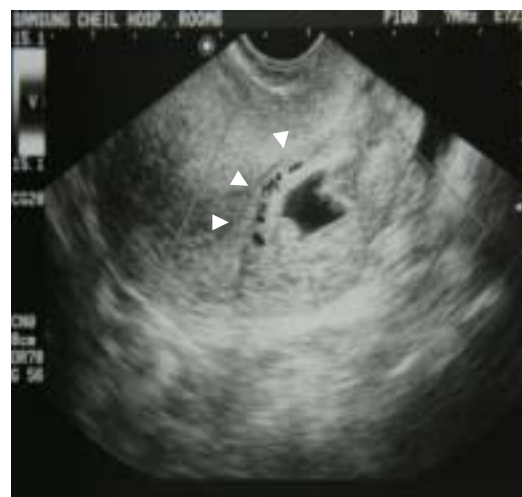

Figure 2. Colour Doppler ultrasonography. The prominent peritrophoblastic flow (arrow heads) is demonstrated around the gestational mass.

ballooning 3D 가

blastic shell peritrophoblastic flow tropho- 가

2). (Figure 14,15 Yovichj 가 (high fundal tran- sfer) 50 μL 가

29 가 15 95% 가

cervico-uterine junction 1 cm 가 14,16 가

가 1924 Perli 가 10

1974 40 가 2-12 가

Uterine sound 가

tract 가

(curette) 가 가

가 3 Maymon 2002 가

2 13,17 2001 10

5 β-hCG 1, 3 1670, Khalifa

130, 34 mIU/ml 가 47 hystero- 1 가

scopy tract가 false tract 가 false passage

18 Hamilton 가 ET technique catheter

19 2.2~5.8% 가 (endometrial gland) 가 4,6 가

1 가 2 5 가

가 가 가

2~6

가

11

22

hyperosmolar glucose

methotrexate

ponade

vasopressin

9,13,17

methotrexate

balloon tam-

가

가

methotrexate

7,8

8~12,17

가

pressin

vaso-

가

3

가가

1

13

3D

peritrophbla-

가

가

가

가

ing

balloon-

가

가

가

가

19

가

20

가

1. Anonymous Assisted reproductive technology in the United States: 1999 results generated from the American Society for Reproductive Medicine/Society for Assisted Reproductive Technology Registry. *Fertil Steril* 2002; 78: 918-31.
2. Perli H. Cited from McGowan L. Intramural pregnancy. *JAMA* 1965; 192: 141-3.
3. McGowan L. Intramural pregnancy. *JAMA* 1965; 192: 637-9.
4. Fait G, Goyert G, Sundareson A, Pickens A Jr. Intramural pregnancy with fetal survival: case history an discussion of etiologic factors. *Obstet Gynecol* 1987; 70: 472-4.
5. Achmatowicz L. Pregnancy inside uterine wall in fibromatous uterus. *Lancet* 1952; 2: 63-6.
6. Ginsburg KA, Quereshi F, Thomas M. Intramural ectopic pregnancy implanting in adenomyosis. *Fertil Steril* 1989; 51: 354-7.
7. Cava EF, Russell WM. Intramural pregnancy with uterine rupture; case report. *Am J Obstet Gynecol* 1978; 131(2): 214-6.
8. Tucker SW. Laparoscopic management of an intramural pregnancy. *J Am Assoc Gynecol Laparosc* 1995; 2: 467-70.
9. Kinue K, Katsuo I, Hirokazu M, Naomi O, Masami N, Kaoru S. A case of successful conservative chemotherapy for intramural pregnancy. *Fertil Steril* 1999; 72: 744-6.
10. 1974; 17(12): 761-5.
11. MRI
12. 1998; 41(10): 2652-5.
13. Maymon R, Halperin R, Mendlovic S, Schneider D, Herman A. Ectopic pregnancies in a Caesarean scar: review of the medical approach to an iatrogenic complication. *Hum Reprod Update* 2004; 10(6): 515-23.
14. Cohen J, Mayaux MJ, Guihard-Moscato ML, Schwartz D. In-vitro fertilization and embryo transfer: a collaborative study of 1163 pregnancies on the incidence and risk factors of ectopic pregnancies. *Hum. Reprod.* 1986; 1: 255-8.
15. Yovich JL, Turner SR, Murphy AJ. Embryo transfer technique as a cause of ectopic pregnancies in in vitro fertilization. *Fertil Steril* 1985; 44: 318.
16. Herve Fernandez, Amelie Gervaise. Ectopic pregnancies after infertility treatment: modern diagnosis and therapeutic strategy. *Hum Reprod Update* 2004; 10: 503-13.
17. 2004; 47(9): 1743-7.
18. Khalifa Y, Redgment CJ, Yazdani N, Taranissi M, Craft IL. Intramural pregnancy following difficult embryo transfer. *Hum Repro* 1994; 9: 2427-8.
19. Hamilton CJ, Legarth J, Jaroudi KA. Intramural pregnancy after in vitro fertilization and embryo transfer. *Fertil Steril* 1992; 72: 744-6.
20. Ha HK, Jung JK, Jang SJ, Nam Koong SE, Kim SJ, Kin JY, et al. MRI imaging in diagnosis of rare forms of ectopic pregnancy. *Am J Roentgenol* 1993; 160: 1229-32.